61



62



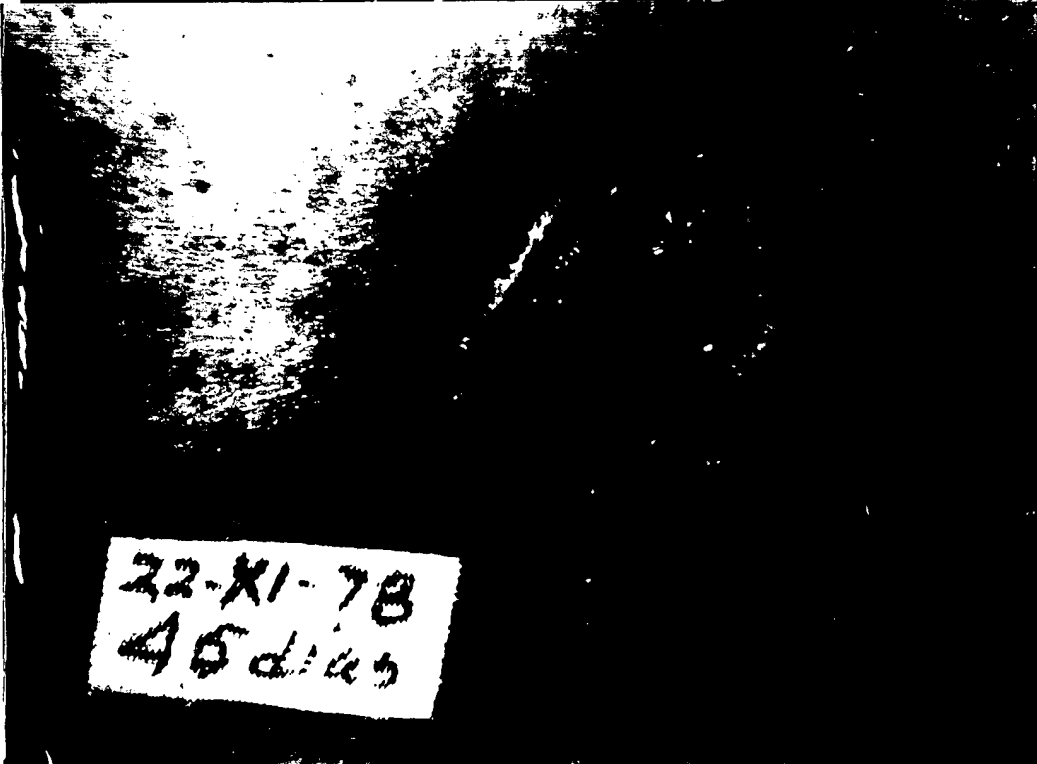

63

22-XI-78  
46 dia

BEST AVAILABLE COPY

NECK LESION  
SQUAMOUS CELL  
APR AGE 60



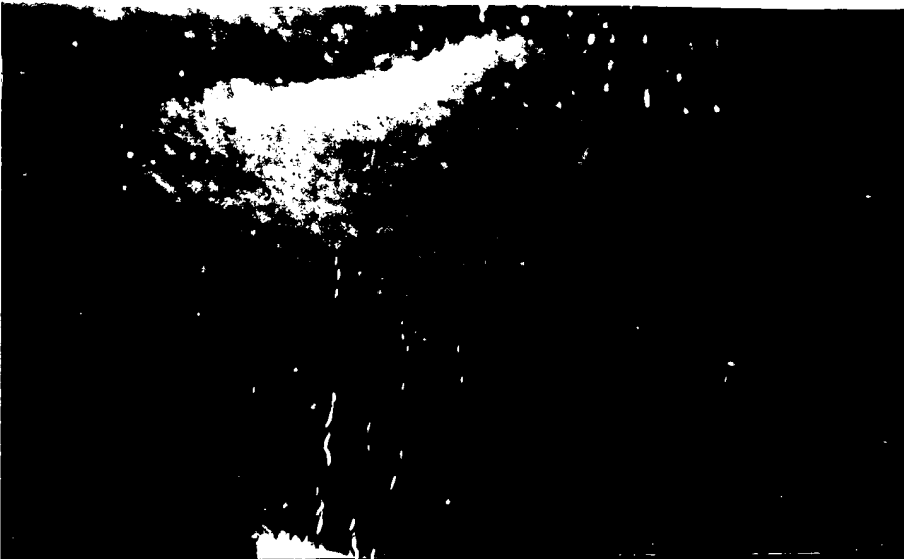

64



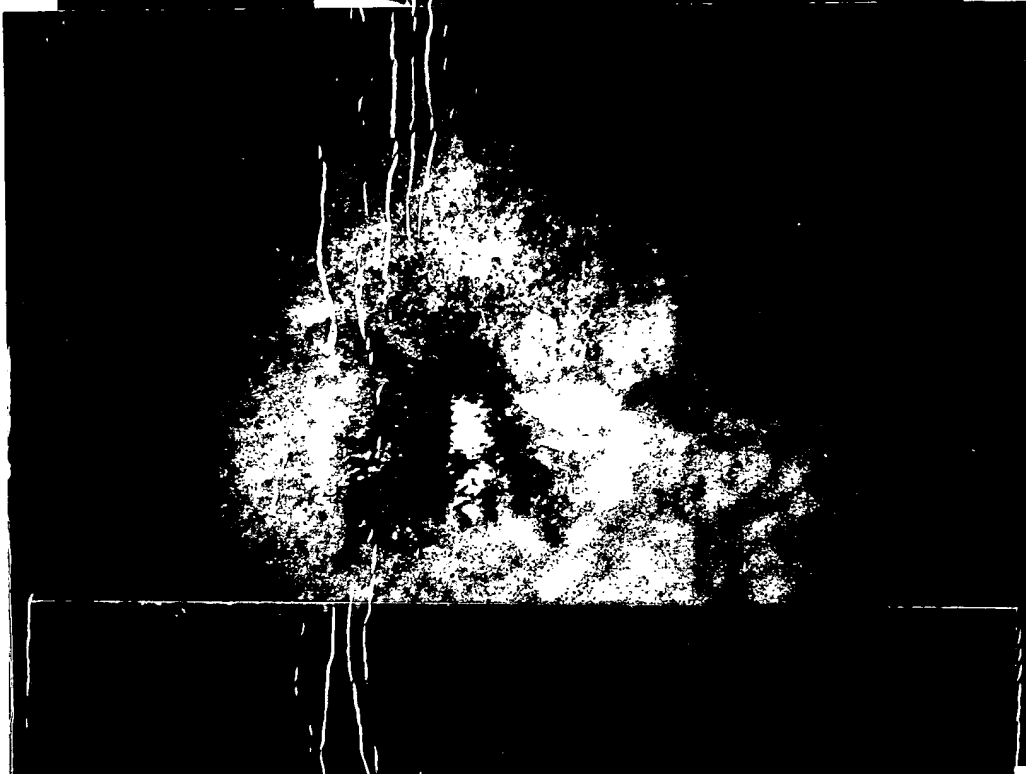

65



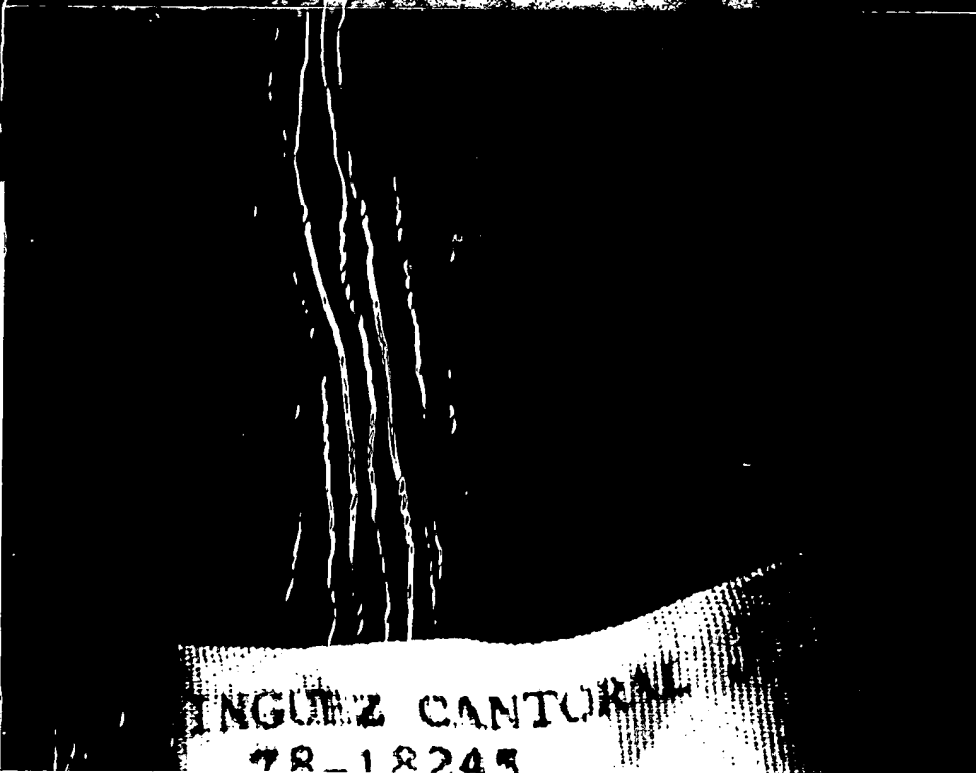

66

INGUEZ CANTORAL

78-18245

BEST AVAILABLE COPY